Surface Anatomy and Boundaries

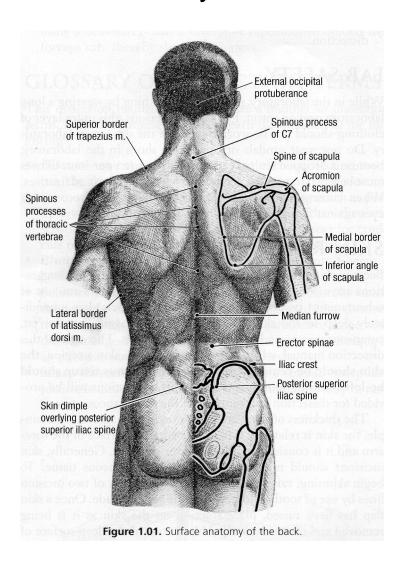

Skeleton of the Back - Overview

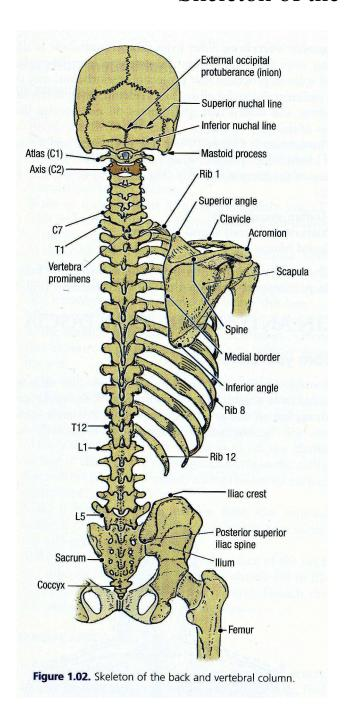

Skeleton of the Back – Cervical Region

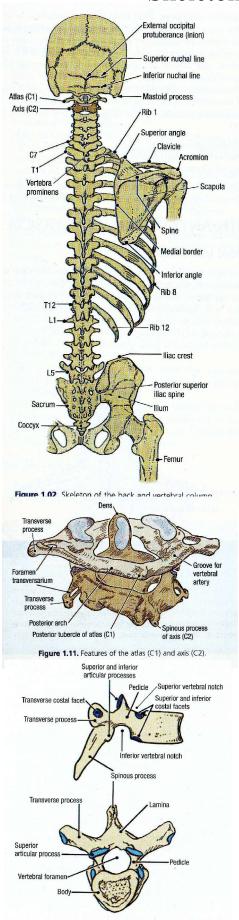

Figure 1.03. Typical thoracic vertebra in lateral and superior view.

Greater Occipital Nerve and Artery

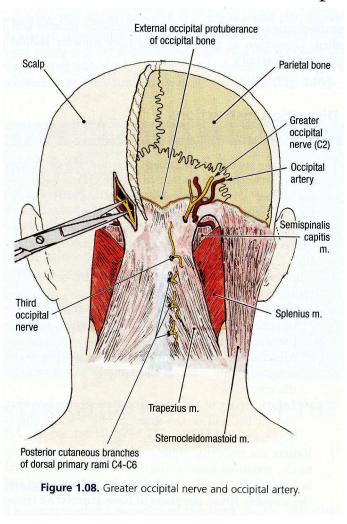

$Superficial\ Muscles\ of\ the\ Back-Trapezius\ and\ Latissium us\ Dorsi$

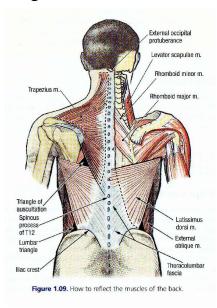

$Superficial\ Muscles\ of\ the\ Back-Rhomboids\ and\ Levator\ Scapulae$

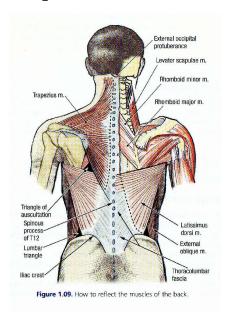

Rotation of the Scapula

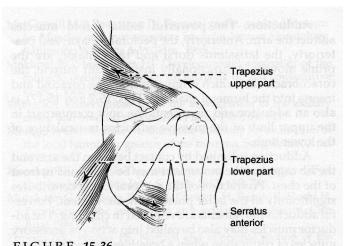

FIGURE 15-36. The muscles that rotate the scapula upward during abduction of the arm.

Intermediate and Deep Muscles of the Back – Serratus Posterior Superior and Serratus Posterior Inferior

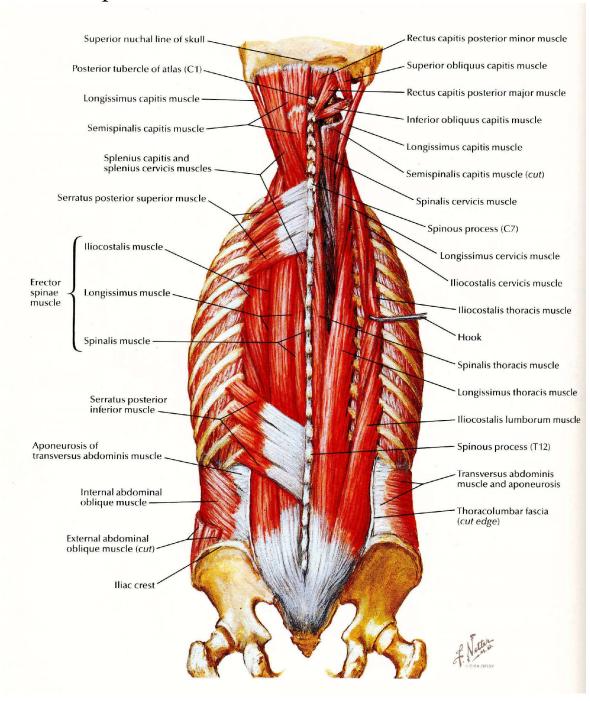

Deep Muscles of the Back – Cervical Region

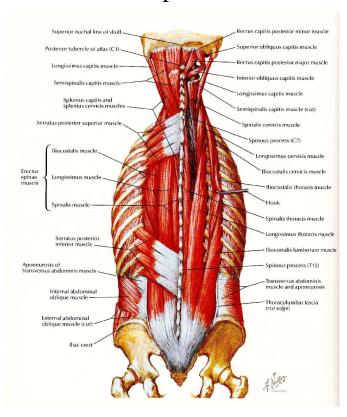

Deep Muscles of the Back – Thoracic Region

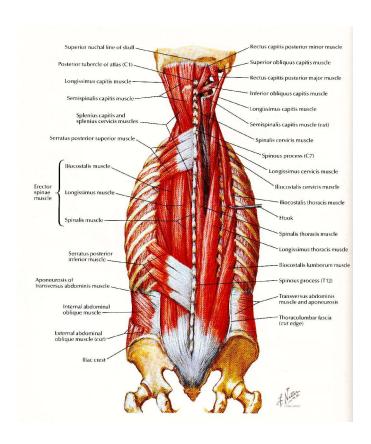

Deep Muscles of the Back – Transversospinal Group

