1. Levator Scapular M.
2. Scalenus Posterior
3. Scalenus Medius
4. Scalenus Anterior
5. Subclavius
6. Spinal Accessory N.
7. Ventral Ramus C5
8. Ventral Ramus C6
9. Ventral Ramus C7
10. Ventral Ramus C8
11. Spinal Accessory N.
12. Dorsal Scapular N.
13. Long Thoracic N.
14. Suprascapular N.
15. Phrenic N.
16. Subclavian A.
17. Thyrocervical Trunk
18. Transverse Cervical A.
19. Dorsal Scapula A.
20. Suprascapular A.



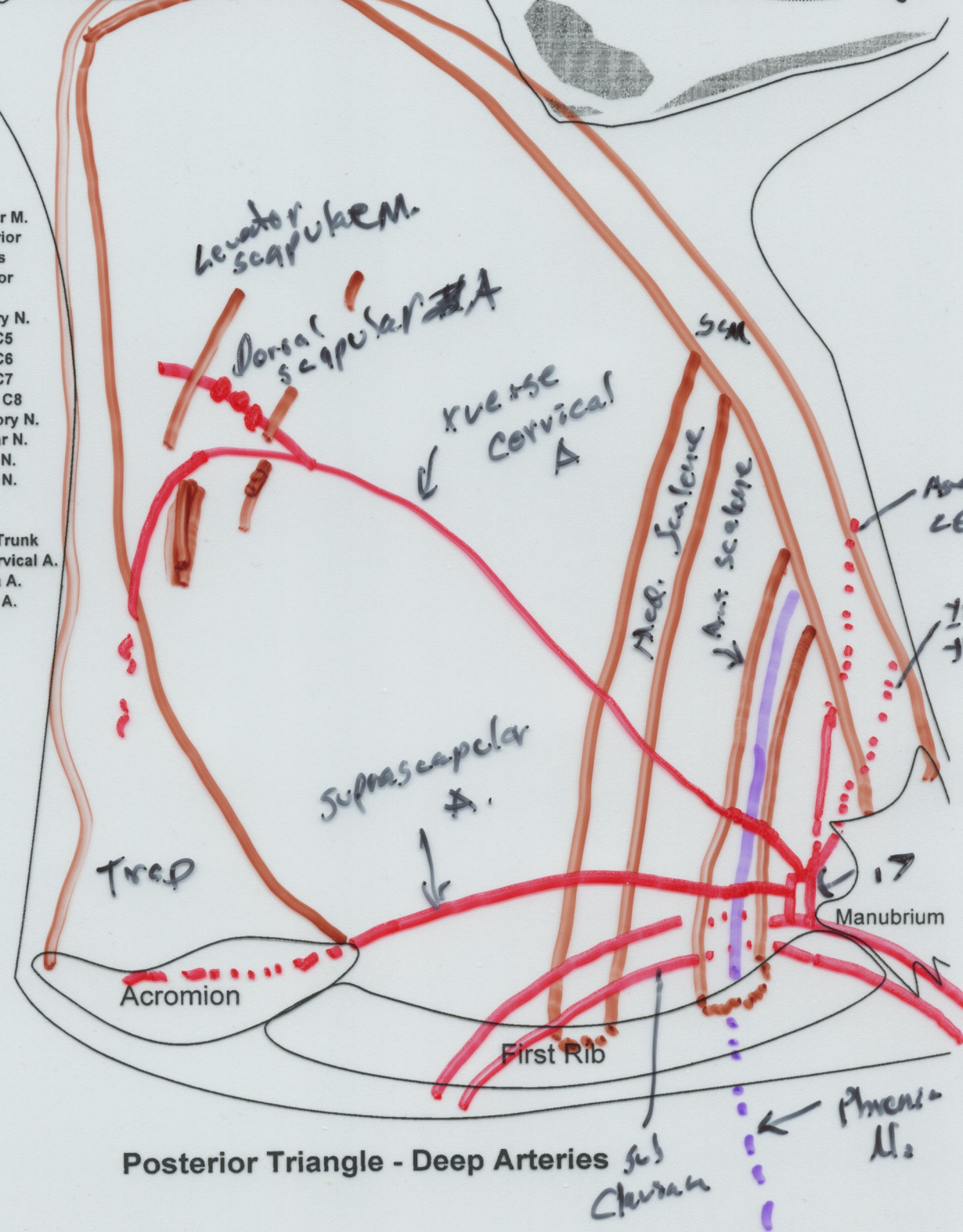

Posterior Triangle - Deep Arteries

subclavian