Oral Cavity 30.1



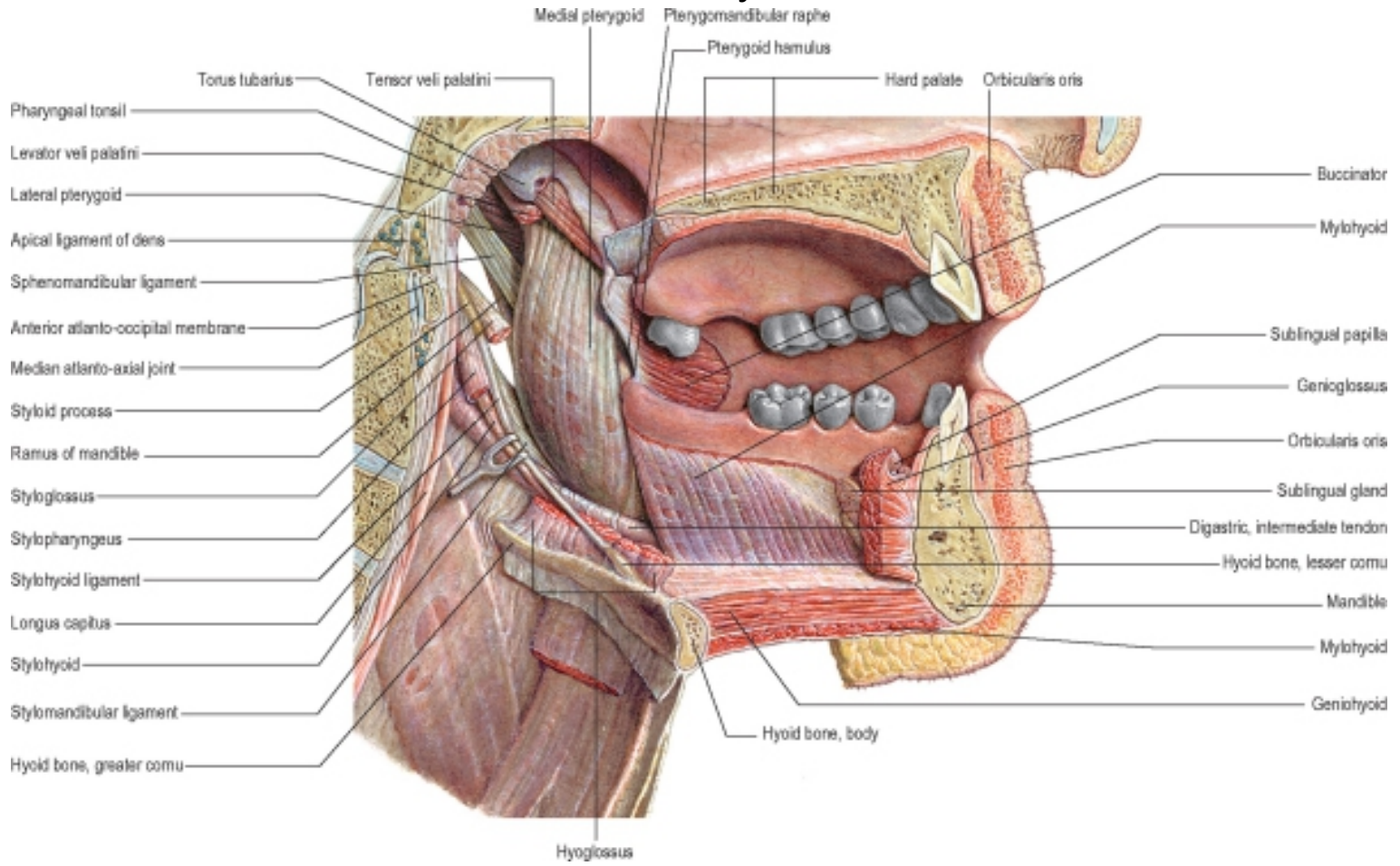

Tongue – Dorsal View 30.5



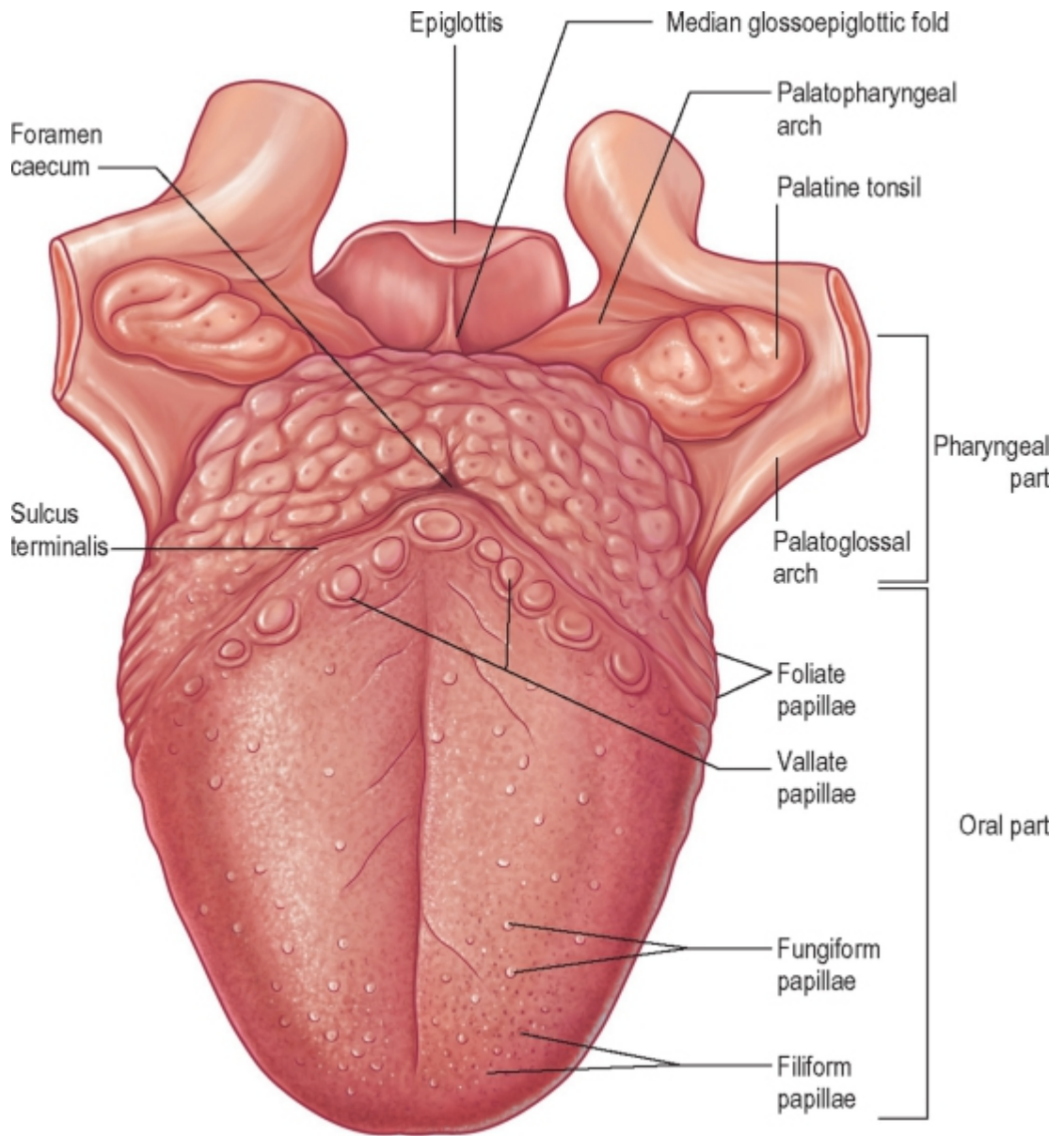

Muscles of Tongue and Pharynx 30.6



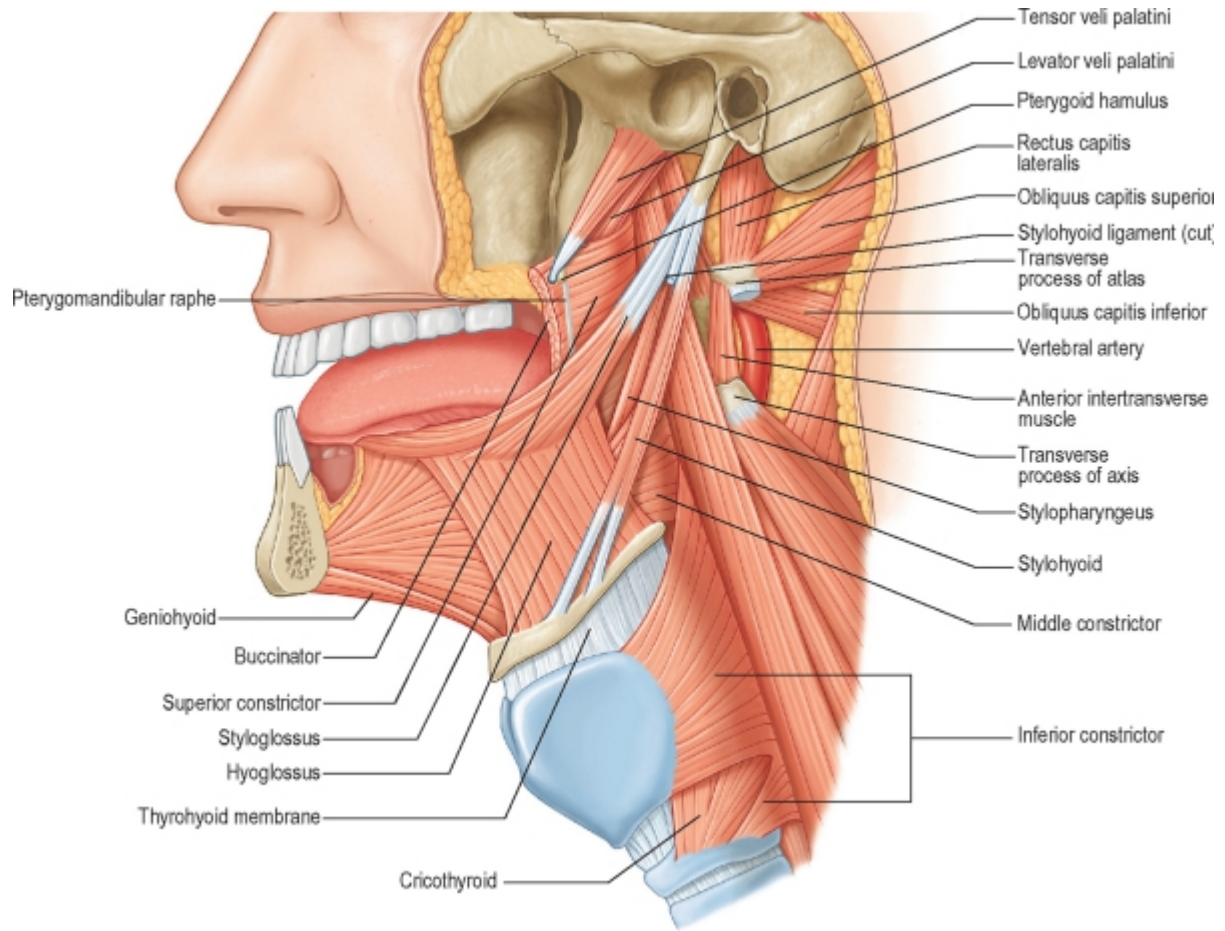

Tongue – Medial View 30.8



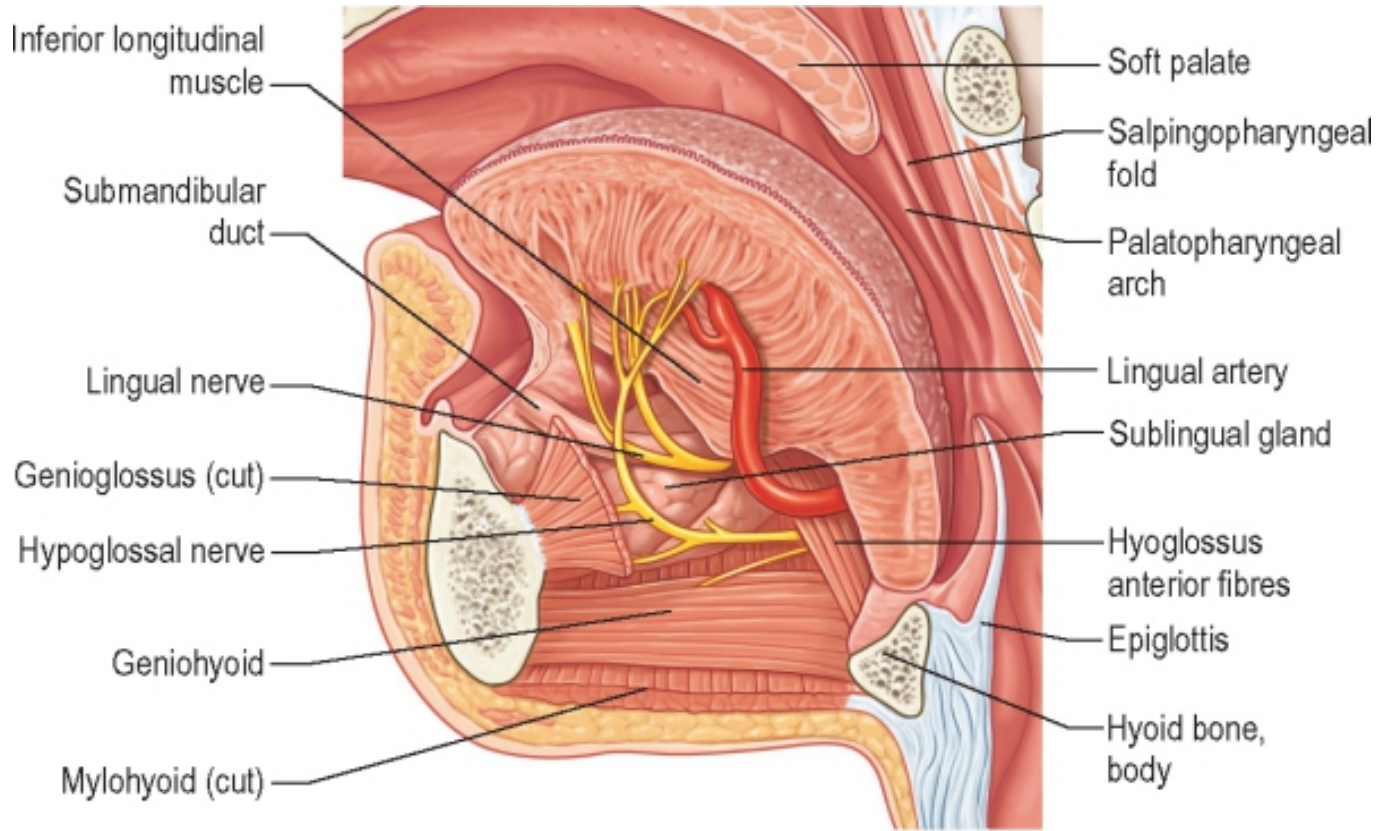

Lingual Nerve and Submandibular Duct 30.10

