

Figure 2.01. Surface anatomy of the upper limb.

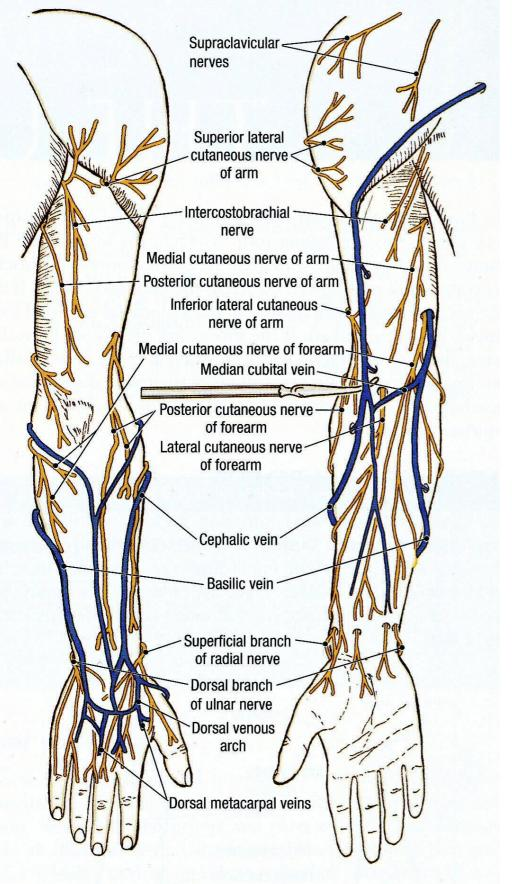

Figure 2.03. Cutaneous nerves and superficial veins.

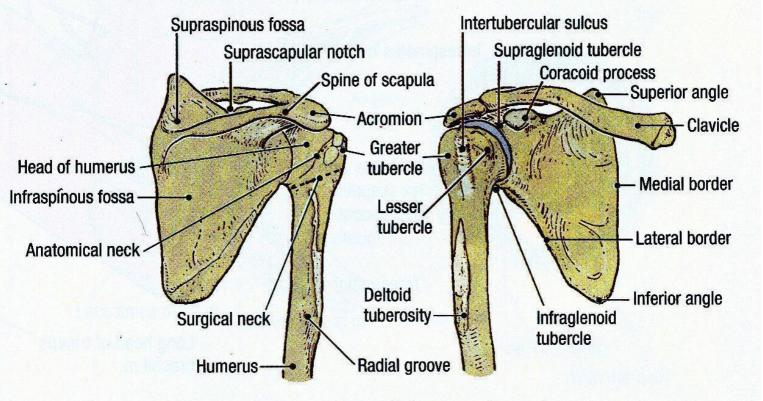

Figure 2.04. Skeleton of the scapular region.

Posterior view

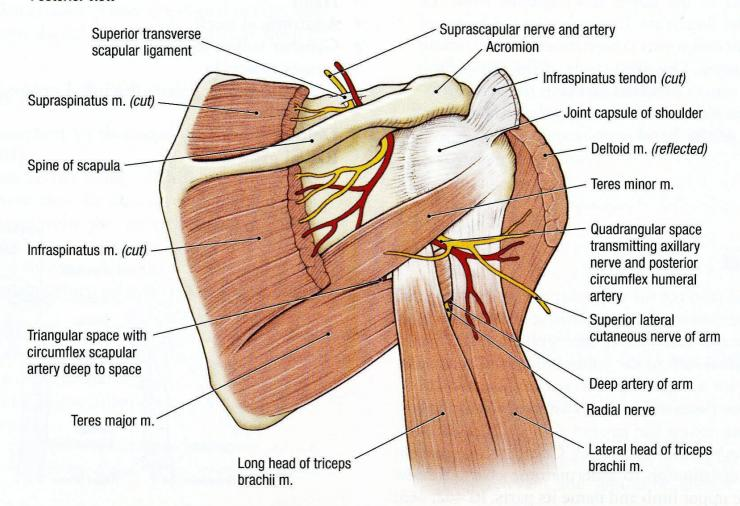

Figure 2.05. Blood and nerve supply to the posterior aspect of the shoulder.

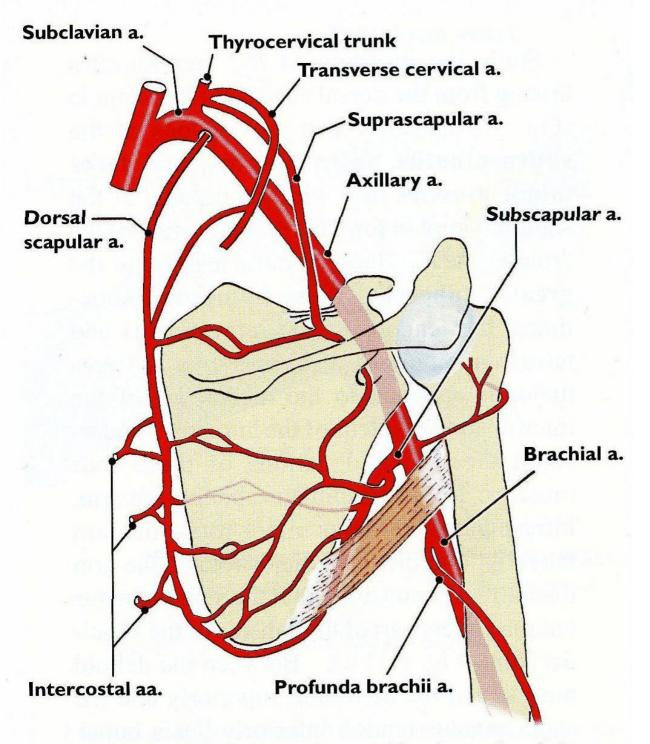

Figure 6.8. Extensive collateral blood supply of the scapular region.

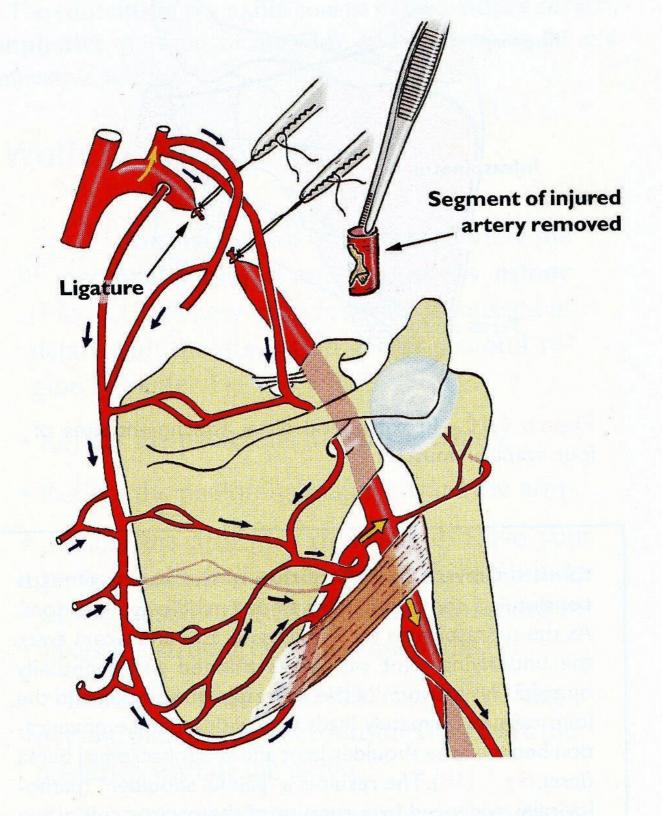

Figure 6.9. Collateral circulation to arm after ligation of the axillary artery. Arrows indicate dirrection of adjusted blood flow.